Apert Hand : A Follow-up Study of 7 Patients for 10 or More Years

Reiji NISHIMURA, Shintaro MATSUURA, Takeshi MIYAWAKI, and Mitsuru UCHIDA

Department of Plastic and Reconstructive Surgery, The Jikei University School of Medicine

ABSTRACT

Background : Apert syndrome is characterized by craniosynostosis, midfacial hypoplasia, and severe deformities of the hands. The deformities of hands significantly affect the daily activities of patients, and to correct the hands many procedures have been reported. However, the effects of procedures are unclear because previous studies have had few patients and short follow-up periods. In the present study, we observed patients with Apert syndrome followed up for ≥ 10 years after complete separation of syndactyly.

Methods : The subjects were 7 patients with Apert syndrome (deformity of Upton classification type I in 2 patients, type II in 4 patients, and type III in 1 patient). Their mean age was 21 years, and the mean follow-up period after digital separation was 19 years. The range of motion, radiographic findings, the Disabilities of the Arm, Shoulder, and Hand Questionnaire (DASH) score, and the motion of digits in daily tasks were investigated.

Results : Because of their impaired tip pinch, all patients had difficulties dealing with small objects. An inverse relationship between intelligence quotient and the DASH score was suggested.

Conclusions : The complete separation of syndactyly might be insufficient for the handling of small objects. An additional procedure to enhance tip pinch motion is required.

(Jikeikai Med J 2017; 64: 45-51)

Key words : Apert syndrome, Apert hand, postoperative function, developmental disorder, long-term study

INTRODUCTION

Apert syndrome is a congenital syndromic craniosynostosis first described by Eugène Apert in 1906. This syndrome is characterized by craniosynostosis, midfacial hypoplasia, complex syndactyly affecting multiple digits of the hands, and complex syndactyly of the feet¹. In addition, this syndrome is associated with mental retardation in most patients². Apert syndrome is uncommon, with an incidence of approximately 15 per one million newborns³. Apert syndrome is caused by a mutation in the fibroblast growth factor receptor 2 gene on chromosome 10. Although the mutation can be inherited as an autosomal dominant trait is most often a de novo mutation⁴.

The deformity of hands in Apert syndrome (Apert hand) includes a wide spectrum of bone (complex) and skin (simple) syndactyly and symphalangism. Typical deformities include complex syndactyly between the index, middle, and ring fingers; simple syndactyly between the ring and little fingers; a shortened and radially inclined thumb; and

Received for publication, June 6, 2017

西村 礼司, 松浦愼太郎, 宮脇 剛司, 内田 満

Mailing address : Reiji NISHIMURA, Department of Plastic and Reconstructive Surgery, The Jikei University School of Medicine, 3-25-8 Nishishinbashi, Minato-ku, Tokyo 105-8461, Japan.

E-mail: nishimura@jikei.ac.jp

symphalangism. Other anomalies observed are of the intrinsic muscles, vessels, nerves, and tendon insertions⁵. Apert hands are most often divided with the Upton classification on the basis of their severity into 3 basic categories : type 1, the flat, spade-like hand; type 2, the constricted, cupped, mitten hand; and type 3, the tightly coalesced hoof or rosebud hand^{1.5}. These hand deformities severely affect the activities of daily living and are challenging for hand surgeons to repair.

Although Apert syndrome is rare, many procedures for treating Apert hand have been reported. Most procedures have been described with only expert opinions based on small numbers of patients and limited terms of follow-up. Therefore, each procedure's precise effect on hand function is unknown, and the borderline between correctable and uncorrectable abnormalities remains unclear⁶.

The basic procedure for treating Apert hand is the digital separation of syndactyly. This separation enables independent motion of the metacarpophalangeal joints and improves the function of the hand. Recently, the effect of early syndactyly release on carpal and digital growth has been shown on the basis of radiographic evidence⁷. To maximize the hand's potential for growth, complete separation should be performed before the age of 2 years^{8,9}. After digital separation, additional procedures are controversial. Because Apert syndrome is rare, large comparative studies are extremely difficult to perform. Therefore, the precise records of long-term follow-up and the accumulation of these records are especially important to choose the optimal procedure for Apert hand.

The purpose of the present study was to obtain data suggesting the optimal procedures for treating Apert hands by assessing 7 patients followed up for ≥ 10 years after complete separation of syndactyly.

METHODS

Patients

From 1974 through 2013, we performed surgery for 42 patients with Apert hand. Of these patients, 7 had been followed up for \geq 10 years and were the subjects of the present study (Table 1). Their present mean age was 21 years (range, 11-39 years), and the mean length of follow-up after digital separation was 19 years (range, 10-36 years). The Upton classifications of the deformities were type I in 2 pa-

tients, type II in 4 patients, and type III in 1 patient. The intelligence quotient (IQ) was measured in 4 patients. The mean age at completion of digital separation was 23.6 months (range, 14–35 months).

Most patients were able to perform all activities of daily living but lived with their parents and did not have a job. Exceptions were patient 2, who stayed at day care facilities after graduating from a school for the handicapped, and patient 5, who worked at a facility for disabled workers by washing dishes and delivering boxed lunches.

Objective variables

Objective variables investigated were range of motion (ROM) and radiographic findings.

Subjective variables

The subjective variables investigated were Disabilities of the Arm, Shoulder, and Hand Questionnaire (DASH) scores. The DASH score ranges from 0 to 100. A higher score indicates a more severe level of disability, and a lower score indicates a lower level of disability. To fill out the questionnaire, patients with developmental disorders were assisted by their parents.

Additional tasks

Patients were observed while performing daily tasks : writing with a pen, picking up coins and clips, handling chopsticks, typing on a computer, turning the pages of a book, and peeling a sticker. The patients' use of their digits during these tasks was observed. In particular, the ability to peel a sticker from its backing is a helpful assessment tool for measuring the function of the thumb¹⁰.

Correlations

Correlations between Upton classification/DASH score, DASH score/IQ, and Upton classification/ROM were determined by calculating Spearman's correlation coefficients. If P < 0.05, differences were considered statistically significant.

This study was approved by the ethics committee of The Jikei University School of Medicine (approval number: 26-378). December, 2017

Table 1. Patient characteri	istics
-----------------------------	--------

Patient	Present age (years)	Upton classification	IQ	Age during procedures (months)
1	39	Π	70	< 14 : Rt 1/2 separation
				< 14 : Lt 1/2 separation
				14: Rt 2/3, 4/5 separation, thumb osteotomy
				15: Lt 2/3 separation, thumb osteotomy
				18: Rt 3/4 separation (with groin flap)
				22: Lt 3/4 separation (with groin flap)
				35: Lt 4/5 separation
2	31	I — <13: Rt		< 13: Rt 1/2 separation
				< 13 : Lt 1/2 separation
				13: Lt 2/3 separation
				20: Rt 3/4 separation
				25: Lt 3/4 separation
				26: Rt 2/3, 4/5 separation
3	11	II	57	6: bilateral 1/2, 3/4 separation
				14 : bilateral 2/3, 4/5 separation
				14 : bilateral thumb osteotomy
4	13	II 9		10 : bilateral 1/2, 4/5 separation
				11 : bilateral 2/3 separation
				18: Lt 3/4 separation
				18: Rt 3/4 separation
5	25	III	—	3: Rt 1/2, 3/4 separation
				4: Lt 1/2, 3/4 separation
				13: Rt 2/3 separation
				28 : Lt 2/3, 4/5 separation
				29: Rt 4/5 separation
6	13	Ι	77	21 : bilateral $3/4$ separation ; double Z-plasty (1^{st} web, radial side of thumb)
				25 : bilateral 2/3, 4/5 separation
7	16	II	_	21: Lt 3/4 separation
				22: Rt 3/4 separation
				29: Rt 2/3, 4/5 separation
				30 : Lt 2/3, 4/5 separation

IQ: intelligence quotient; Lt: left; Rt: right

RESULTS

Objective variables

Photographs and radiographs were obtained before digital separation and during the present study (Fig. 1). Although some interphalangeal joints were preserved before surgery, all such joints, including those of the little finger, were ankylosed at the time of investigation. In addition, synostosis between the proximal fourth and fifth metacarpals was observed in all patients.

The ROM was markedly limited in all patients, but 2 patients with type I deformities (patients 2 and 6) showed good total active motion (TAM) (Table 2). Mean TAM was correlated with the Upton classification (r = 0.896, p =

0.003, Fig. 2a). Because almost all interphalangeal joints were stiff, TAM reflects the ROM of the metacarpophalangeal joints.

Subjective variables

The DASH scores were highly variable in 2 patients with type I deformities and in 3 patients with type II deformities. However, the DASH score was not found to be correlated with the Upton classification (r = -0.139, p = 0.382, Fig. 2b). In patients 1, 4, and 6, the IQ was > 60, and DASH scores were low and favorable. Conversely, patient 3 had an IQ < 60 and a high, poor DASH score. The DASH score was found to be correlated with the IQ (r = -1.000, p = 0.042, Fig. 2c).

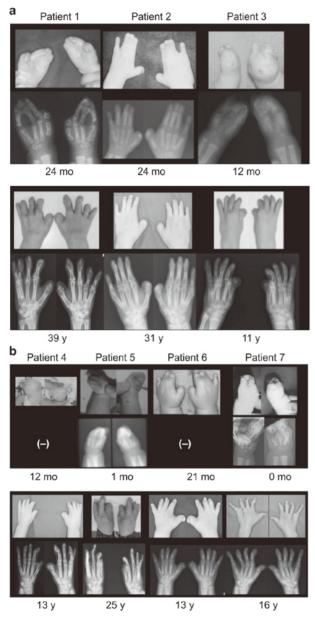

Fig. 1. Photographs and radiographic images obtained before digital separation (upper row) and during the present study (lower row) of (a) patients 1-3 and (b) patients 4-7.

Additional tasks in each patient

All patients were able to smoothly perform most daily tasks. Furthermore, some patients were able to perform hand tasks that were more difficult. One patient was able to pick up small pieces of food with chopsticks (Fig. 3). Two patients were able to type and use E-mail, and 1 patient was able to play a piano and a wind synthesizer.

However, all patients had difficulty dealing with small

Table 2. Total active range of motion in degrees

	Digits of the right hand					Digits of the left hand				
Patient	1	2	3	4	5	1	2	3	4	5
1	30	30	30	30	0	30	30	30	30	0
2	30	50	65	50	50	20	65	60	60	40
3	46	20	18	24	50	70	30	40	30	40
4	35	30	30	10	10	60	40	15	30	5
5	26	10	10	14	2	30	30	16	4	2
6	60	70	35	30	60	50	40	40	30	45
7	15	13	20	10	15	10	30	16	14	15

Digits: 1, thumb; 2, index; 3, middle; 4, ring; 5, little

objects, such as shirt buttons and coins. One patient picked up small objects using a pinch between the ring finger and thumb, and the other patients used mainly a scissor pinch (Fig. 4).

Peeling tasks were observed in 3 patients (patients 1, 4, and 6). All 3 patients were able to peel a sticker from a plastic sheet, but their method of peeling was not uniform. Patient 1 peeled a sticker by first raising an edge of the sticker using the tip of the right little finger or left index finger and then removing the sticker using a scissor pinch between the left index and middle finger. Patient 4 peeled a sticker by first raising an edge of the sticker using a scissor pinch between the middle and ring fingers, and finally removing the sticker using a key pinch (Fig. 5). Patient 6 initially raised an edge of the sticker using the tip of the index finger and then pronated the forearm and peeled the sticker using a key pinch.

DISCUSSION

To the best of our knowledge, almost no studies have examined the long-term outcome of Apert hand; the only study to do so included 5 patients with a mean age of 50 years and suggested that early digital separation is crucial for improving hand function¹¹. This digital separation is the basic procedure for treating Apert hand. To clarify the effect of this procedure on hand function, long-term results should be evaluated because the function of a congenitally malformed hand is determined both by surgery and by the growth from childhood to adulthood. An effective treatment for symphalangism has not been established; as a result, ROM in Apert hand is difficult to normalize. Therefore, af-

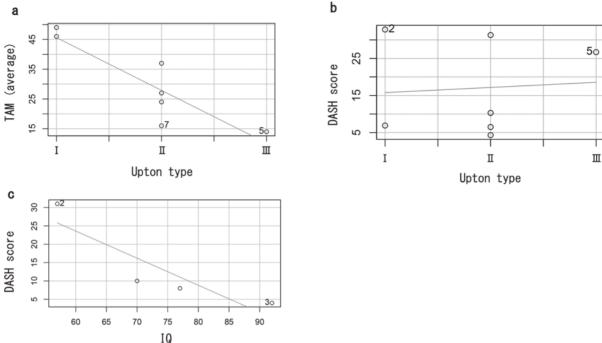

The mean total active movement (TAM) score was correlated with the Upton classification (r = 0.896, p = 0.003, a). The Fig. 2. Disabilities of the Arm, Shoulder, and Hand Questionnaire (DASH) score was not found to be correlated with the Upton classification (r = -0.139, p = 0.382, b). The DASH score was found to be correlated with the intelligence quotient (r = -1.000, p = 0.042, c).



Fig. 3. Patient 1 was able to use chopsticks.

ter complete digital separation, the main targets of the operations are the shapes and fixed angles of the deformed digits.

In the present study, all patients, who had been followed up for ≥ 10 years after the digital separation, had difficulties handling fine objects, most often with a scissor pinch. The scissor pinch is inferior to a tip pinch for finesse and strength. If a tip pinch can be performed, the hand will be more useful. Upton has repeatedly demonstrated that excision of fourth-fifth metacarpal synostosis allows pinching between the thumb and little finger^{5,12}. However, we consider the thumb-to-index finger pinch to be a more physiologic and potentially stronger pinch. Patient 6 used a pinch between the thumb and ring finger to handle small clips and used a key pinch to peel stickers. The pinches the patient used might be due to the difference in strength needed to perform each task. In addition, we found that the ROM of the little finger, which is considered to be the most mobile digit in Apert hand⁸, was not better than that of other fingers.

To allow the thumb to be opposed in patients with Apert hand, we have recently started to more aggressively correct its deformities. We expand the first web by a local flap, correct the radial deviation of the thumb by an osteotomy, and elongate the thumb by distraction osteogenesis. After these procedures, flexion osteotomy of the index finger might be needed. A recent example of our procedures is on the hand of a 4-year-old child with type II deformity (Fig. 6), who was not a subject of this study. To determine the effect of these procedures on hand function, an adequate number of patients treated with the same procedures must

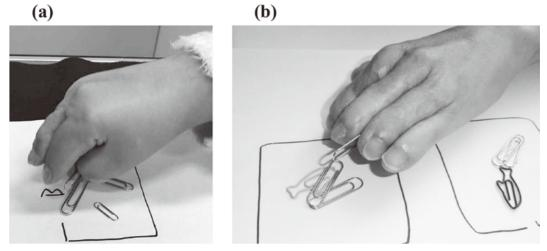

Fig. 4. (a) Patient 6 pinched clips between the ring finger and thumb. (b) Patient 1 picked up clips by scissor pinch.



Fig. 5. Patient 4 peeled off a sticker using all digits of a hand.

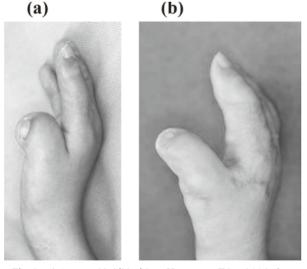

Fig. 6. A 4-year-old child with an Upton type II hand (a) before thumb correction; (b) after thumb elongation, radial deviation correction, and first web deepening.

be subjects and their ability to handle small objects must be evaluated.

The present study found an inverse relationship between IQ and DASH score and suggests the severity of deformity does not define the disability. Of 2 patients with the mildest deformity, 1 had the lowest DASH score. Although the patient appeared to have mental retardation, the IQ had not been determined.

Another finding of the present study is that for the sticker peeling task, patients 1 and 4 used the combination of fingers and key pinch, which is not the usual way to peel a sticker. Patients with deformed hands need the ability to apply their limited hand skills to activities of daily living. This need may be a reason why the DASH score in the present study was affected more by the severity of developmental disorders than by the severity of deformities. This result is consistent with the opinions of Kasser and Upton¹³ and of Hovius¹⁴, who suggested that the level of function in Apert syndrome depends more on intellectual capacities

than on the severity of extremity deformities.

Because Apert hand is a rare condition, studying a patient population large enough for statistical comparisons is difficult. The small population of the present study prevented us from making general conclusions based on our results. For a general conclusion to be made, a long-term study must have an adequate number of patients with an equal number of deformities of each Upton classification. In addition, we did not perform metacarpal release. Continued use of the little finger after the separation of fourth-fifth metacarpal synostosis might prevent the finger from ankylosing.

CONCLUSION

In the present study we reported ROMs, DASH scores, and general hand functions in patients with Apert hand who had been followed up for ≥ 10 years after complete separation of syndactyly. In all patients, ROM was limited at the time of evaluation. In patients with mild developmental disorders, the DASH score was favorable. All patients had difficulty handling fine objects. We hypothesize that correction of thumb deformities would enable the tip pinch between thumbs and index fingers and make the hand more useful. To evaluate the effect of this correction on hand function, uniform surgical procedures, long-term follow-up, and the quantification of the handling function are needed.

REFERENCES

 Rayan GM, Upton J. Apert syndrome. In: Rayan GM, Upton J, editors. Congenital hand anomalies and associated syndromes. Berlin: Springer; 2014. p. 371-5.

- Lajeunie E, Cameron R, Ghouzzi VE, Parseval ND, Journeau P, Gonzales M, et al. Clinical variability in patients with Apert's syndrome. J Neurosurg. 1999; 90(3): 443-7.
- Cohen MM. Apert syndrome. In : Cohen MM, Maclean RE, editors. Craniosynostosis. 2nd ed. New York : Oxford University Press; 2000. p. 316-53.
- Tavetjarn R, Tarnow P, Maltese G, Fischer S, Sahlin PE, Kolby L. Children with Apert syndrome as adults : a follow-up study of 28 Scandinavian patients. Plast Reconstr Surg. 2012; 130(4): 572e-6.
- Upton J. Classification and pathologic anatomy of limb anomalies. Clin Plast Surg. 1991; 18(2): 321-55.
- Smith GD. Commentary on Kim et al.: characteristic radiographic features of the central ray in Apert syndrome. J Hand Surg Eur. 2013; 38(3): 265–6.
- Kim JH, Rhee SH, Gong HS, Lee HJ, Kwon ST, Baek GH. Characteristic radiographic features of the central ray in Apert syndrome. J Hand Surg Eur. 2013; 38(3): 257-64.
- Zuker RM, Cleland HJ, Haswell T. Syndactyly correction of the hand in Apert syndrome. Clin Plast Surg. 1991; 18(2): 357-64.
- Kay SP, McCombe DB, Kozin SH. Deformities of the hand and fingers. In : Wolfe SW, editor. Green's operative hand surgery. 6th ed. Philadelphia : Churchill Livingstone ; 2011. p. 1312-5.
- Zlotolow DA, Tosti R, Ashworth S, Kozin SH, Abzug JM. Developing a pollicization outcomes measure. J Hand Surg Am. 2014; 39(9): 1784-91.
- Giele H. 40 year follow-up study of the function of Apert hand surgery. In : Ogino T, editor. Proceedings of the 5th International symposium on congenital differences of the upper limb. 2000. p. 98-103.
- Upton J. Treatment of the hands and feet in Apert syndrome : an evolution in management (discussion). Plast Reconstr Surg. 2003; 112(1): 13-9.
- Kasser J, Upton J. The shoulder, elbow, and forearm in Apert syndrome. Clin Plast Surg. 1991; 18(2): 381-9.
- Hovius SER. Apert syndrome. In : Neligan PC, Chang J, editors. Plastic surgery. 3rd ed. London : Elsevier ; 2012. p. 610-4.